

Original Article

Histopathological Patterns of Renal Tumours Seen in Nephrectomy Specimens: A Three Year Experience at a Tertiary Care Hospital in Western Part of Rajasthan

Mamta Mehra^{1*}, Pramod², Neelu Gupta³, Lokesh Sharma⁴

^{1*}Assistant Professor, ⁴PG Resident (IInd Year), Dept. of Immuno-haematology & Transfusion Medicine, ²Assistant Professor, Dept. of Physiology, ³Professor & Head, Dept. of Pathology, SP Medical College, Bikaner, Rajasthan, INDIA.

Article History

Received: 22 Mar 2016 Revised: 27 Mar 2016 Accepted: 30 Mar 2016

*Correspondence to: Mamta Mehra Assistant Professor, Dept. Of Immunohaematology & Transfusion Medicine, S.P medical college, Bikaner, Rajasthan. drmamta712@gmail.com

ABSTRACT

Background: Renal tumours comprise a diverse spectrum of neoplastic lesion. A wide variety of both benign & malignant tumours arise from different component of renal parenchyema, notably tubular epithelium.

Aim: This study aimed to assess the pattern of renal tumours in nephrectomy specimens, observe variation if any from the conventional pattern for proper postoperative management.

Material and Methods: A hospital based three years study included 53 nephrectomy specimens received in the Department of Pathology, Sardar Patel Medical College and Associated Group of Hospitals, Bikaner, over a period of three years (January 2011 to December 2013) were subjected for histopathological examination. Specimens were processed and stained with H&E and special staining.

Results: Most common incidence was of malignant tumours in which renal cell carcinoma constitutes largest group, followed by wilm's tumour. It was observed that renal cell carcinoma 41(77.35%) was most prevalent in the 51-60 year age group. Mean age for male was 54.10 years whereas in female it was 44.55 years. **Conclusion:** Renal cell carcinoma has the highest occurrence in the malignant renal cases, followed by wilm's tumour.

KEYWORDS: Malignant renal tumour, Nepherectomy, Renal cell carcinoma.

INTRODUCTION

Primary malignant neoplasm of the renal parenchyma includes adenocarcinoma (70-80%),renal nephroblastoma & various sarcomas of different histologic type. Benign neoplasms are adenoma, oncocytoma & metanephric adenoma and angiomyolipoma. Epithelial tumors are the most common comprising about 58% of all renal tumors & 87% of all malignant renal neoplasms¹. Wilm's tumour, though ranked fifth in frequency among childhood solid tumours.Wilm's tumour is the most common chiloodhood abdominal malignancy.² It is seen primarily in infants, 50% of the cases before the age of 3 years and 90% before the age of 6 years³.

Renal cell carcinoma is the most common primary malignant tumor of the kidney (85%) worldwide and constitutes 2-3% of all visceral malignancies in adults⁴. Men have higher incidence than women (approximately 1.6:1) and vast majority were diagnosed after 65 yrs.

Histologic subtype according to the Heidelberg classification⁵ of Renal cell carcinoma include clear cell ("conventional") adenocarcinoma (80%), papillary (15%), chromophobe (5%), collecting duct (1%), and unclassified (4%).^{6,7} Primary squamous cell carcinoma of the kidney is a very rare entity.⁸ The incidence of renal squamous cell carcinoma among renal tumour is in the range of 0.5-0.8%.⁹ The greatest risk factors for renal malignancies are smoking, obesity, hypertension, occupational exposure of some chemicals & long term uses NSAIDS.¹⁰

Common clinical presentations include pain, palpable mass and haematuria. Other constitutional symptoms are fever, weakness, weight loss & malaise.¹¹

Kidney involved in various pathological processes, some of which may require its surgical removal. Nephrectomy is common procedure in surgical practice.¹² Both benign and malignant tumours occur in the kidney. The kidney are affected by different malignant tumours: 99 percent of renal neoplasm are malignant, with renal cell carcinoma and wilm's tumour being the most common.¹³ The main diagnostic tool for detecting renal cell carcinoma is ultrasound, CT scanning and MRI¹⁴. If the ultrasound shows a mass or cyst, a subsequent CT or MRI with intravenous contrast is the optimal test for diagnosis and staging¹⁵. A detailed and meticulous histopathologic examination of tumour nephrectomy specimens is essential histologic type and to record accecpted histopathological prognostic determinates i.e., tumour size, histologic subtype, nuclear grade and stage in case of malignant renal tumours¹.

The objective of this study was to assess the patterns and morphology of tumours in nephrectomy specimens in a tertiary care hospital, observe variations if any from the conventional pattern, and clinico-morphological correlation for appropriate postoperative management.

MATERIALS AND METHODS

This study was hospital based prorospective study, which was carried out in the Department of Pathology, Sardar Patel Medical College and Associated Group of Hospitals Bikaner, including all clinically suspected and microscopically verified cases in nephrectomy specimens. Histopathological examination of surgical specimens and biopsies were carried out. A properly completed surgical pathology requisition form having patient's identification, age, sex, essential clinical data, findings, investigations such as CT scan, USG and other relevant investigations were also noted.

These biopsies were received in 10% formalin. Gross features of the specimens received, were recorded. Representative sections taken and after processing tissue was embedded in paraffin wax to make blocks after making section in microtome, staining was carried out with Haematoxylin and eosin (H & E) stain / or special stain when required.

RESULTS

This study provides a fair insight into the histological patterns of tumours in nephrectomy specimens in our institution. Among 53 cases, 34 (64.1%) men and 19 (34.84%) women. The mean age of patient at surgery was 54.10 in men and 44.55 in women.

27 Cases underwent radical nephrectomy and 26 cases underwent partial nephrectomy based on the pathological assessment of the patient undergoing surgical treatment with the preoperative diagnosis of renal tumour, 48 (90.56%) cases had malignant, 5 (9.43%) cases had benign.

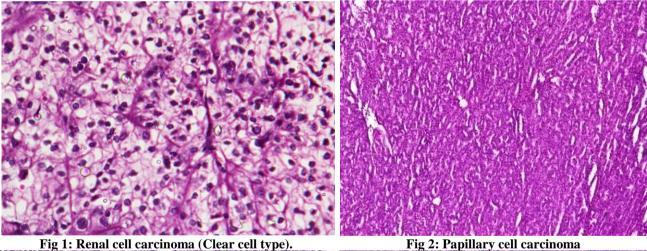

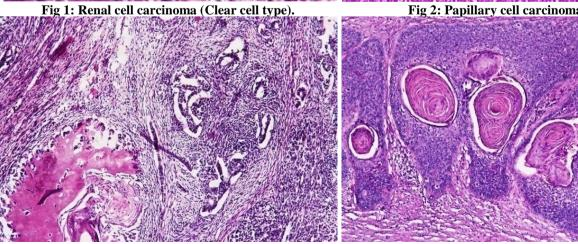

Fig 3: Wilm's tumour (Triphasic type)

Fig 4: Squamous cell carcinoma

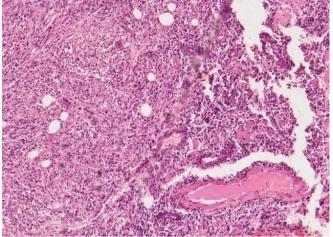

Fig 5: Angiomyolipoma

DISCUSSION

RCC, the eight most common malignancy affecting adults, accounts for between 3% to 4%, solid tumours and approximately 85-90% of all parenchymal renal tumours. RCC is most common in men then in women [ratio2:1], Most tumours present in fifth to seventh decade of life.¹ In our study maximum incidence of renal tumorous conditions is in age group 51-60 years

(31.7%). This finding is consistent with study of Reddy et al⁴ (27.43%). In pediatric age group incidence is (7.54%) which is comparable with study of Reddy et al⁴ (8.85%) and Aimen et al¹⁷.Incidence of both benign (9.4%) and malignant (90.56%) renal tumours is comparable with study of Gunes Mustafa et al¹⁸ while incidence of benign neoplasm is lower and malignant neoplasm higher in study of Latif et al¹ and Reddy et al⁴. Among nephrectomy specimens, 64.15% were males and 34.82% of males, M:F=2:1 The youngest age group of renal tumour case found in one year old patient while the oldest age was a 85 year old patient. In our study, mean age of renal tumorous was 50.85±18.25 years which is consistent with study of Dinesh Pradhan et al¹⁹ and Latif et al¹.In our study 2 cases (3.77%) of oncocytoma, 2cases (3.77%) of angiomyolipoma and one case (1.88%) of multicystic nephroma were reported and having female predilection. Transitional cell carcinoma with only one case (1.88%). It is the most common type of cancer affecting renal pelvis, originated from the urothelial lining of renal pelvis.²⁰ Both transitional and squamous cell carcinoma seen in male adult patient.

Table 1: Gender wise distribution of benign & malignant lesion

Lesions	Males	Females
Benign	-	5
Malignant	34	14
Total	34	19

Table 2. Age wise distribution of nephrectomy specimens				
Age group (Years)	No of cases (n=53)	% Age		
0-10	4	7.54		
11-20	-	-		
21-30	-	-		
31-40	8	15.09		
41-50	12	22.64		
51-60	17	32.07		
61-70	9	16.98		
71-80	2	3.77		
>80	1	1.88		

Table 2: Age wise distribution of nephrectomy specimens

Table 3:	Age distribution of renal tumours	
----------	-----------------------------------	--

Tuble of the distribution of renar funduus							
Age (Years)	Wilm's tumour	RCC	TCC	SCC	Oncocytoma	Angiomyo Lipoma	Multicystic nephroma
0-10	4	-	-	-	-	-	-
11-20	-	-	-	-	-	-	-
21-30	-	-	-	-	-	-	-
31-40	-	7	-	-	-	-	1
41-50	-	6	1	-	1	1	-
51-60	-	16	-	1	-	-	-
61-70	-	6	-	1	1	1	-
71-80	-	2	-	-	-	-	-
>80	-	1	-	-	-	-	-

Mamta Mehra et al. Histopathological Patterns of Renal Tumours Seen in Nephrectomy Specimens

Table 4: Distribution of common renal malignant tumours				
Types	Numbers	%		
Wilm's tumour	4	8.33		
RCC	41	85.41		
TCC	1	2.08		
SCC	2	4.16		
Total	48	100		

Table 5: In	Table 5: Incidence of different renal tumours in various studies					
Ct-rdiag	Veen	Donian	Malianant			

Studies	Year	Benign	Malignant	Total
Latif et al ¹	2011	3(6%)	47(94%)	50
Reddy et al⁴	2012	7(6.19%)	106(93.8%)	13
Gunes Mustafa et al ¹⁸	2012	13(15.7%)	70(84.33%)	83
Our Study	2014	5[9.4%]	48[90.56%]	53

CONCLUSION

This study provides a fair insight into the histological patterns of renal tumours in nephrectomy specimens and its correlation with studies conducted across the world. Follow up of patient is suggestive to know the prognosis and further evaluation.

REFERENCES

1. Latif F, Mubarak M, Kazi JI. Histopathological characteristics of adult renal tumours: a preliminary report. JPMA 2011; 61 : 224.

2. Motzer RJ, Bancer NH, Nanus DM, Renal cell carcinoma. N Engl Journal of Medicine 1996; 355:865-75.

3. Henriksen KJ, Meehan SM, Chang A. Nonneoplastic renal diseasea are often unrecognized in adult tumor nephrectomy specimens : A review of 246 cases. Am J Surg Pathol 2007; 31 : 1703-1708.4. Reddy NB, Reddy KN, Madithati P, Reddy NN, Reddy S, Singh RK. A study of the epidemiologic distribution of renal tumors in Tirupati, Andhra Pradesh. JDr NTR Univ Health Sci 2012; 1:217-21. 5. Kovacs G, Akhtar M,Beckwith BJ, et al. The Heidelberg classification of renal cell tumours. J Pathol 1997;183:131-133.

6. Shanks JH, Pathology of renal cell carcinoma; recent developments. Clin Oncol (R Coll Radiol) 1999;11:263-268.

 Bostwick DG, Eble JN. Diagnosis and classification of renal cell carcinoma. Urol Clin North Am 1999;26:627-635.
 Li MK, Cheung WL. Squamous cell carcinoma of the renal pelvis. J Urol 1987;138:269-71.

9. Holmang S, Lele SM, Johansson Sl. Squamous cell carcinoma of the renal pelvis and the ureter : incidence, symptoms, treatment and outcome. J Urol 2007; 178:51-56 10. Serrano WF, Humphrey PA. Adult Renal Neoplasms. In : The Washington Manual of Surgical Pathology. 2013; 2nd ed 357-371.

11. Ordonez NG, Rosai J. Urinary tract, kidney, renal pelvis and ureter; bladder. In : Rosai and Ackerman's Surgical Pathology 9th ed. 2004; pp 1101-1286.

12. Ghalayini IF. Pathological spectrum of nephrectomies in a general hospital. Asian J Surg 2002;25:163-69.

13. Ozen H, Colowick A, Freiha F S. Incidentally

discovered solid renal masses:What are they? Br J Urol 1993;72:274-76.

14. Zucchetto A, Talamini R, al-Maso L, Negri E, Polesel J et al. Reproductive menstrual and other hormone-related factors and risk of renal cell cancer. Int J Cancer 2008; 23(9) : 2213-2216.

15. Agabegi ED, Agabegi SS. Step up to medicine (step up series). Hagerstwon MD: Lippincott Williams and wilkins.

16. Armed Forces Instituts of Pathology – laboratory methods in histotechnology 1992; pp 139-151.

17. Aiman A, Singh K, Yasir M. Histopathological spectrum of lesions in nephrectomy specimens: A five year experience in tertiary care hospital. J Sci Soc 2013; 40(3) : 148-54.

 Gunes M, Gecit I, Pirincci N, Taken K, Ceylan K. nature of lesion undergoing radical nephrectomy for renal cancer. Asian Pacific J Cancer Preven 2012; 13: 4431-4433.
 Pradhan D, Kakkar N, Bal A, Singh SK, Joshi K. Subtyping of rneal cell tumours; contribution of ancillary techniques. Diagnostic Pathol 2009; 4 : 21.

20. Grignon DJ, Starkel GA. Surgical diseases of the Kidney. In : Silverberg's Principal and Practice of Surgical pathology and Cytopathology; 2006; 4th ed pp 1661-1697.

Source of Support: Nil.

Conflict of Interest: None Declared.

Copyright: [©] the author(s) and publisher. IJMRP is an official publication of Ibn Sina Academy of Medieval Medicine & Sciences, registered in 2001 under Indian Trusts Act, 1882.

This is an open access article distributed under the terms of the Creative Commons Attribution Non-commercial License, which permits unrestricted non-commercial use, distribution, and reproduction in any medium, provided the original work is properly cited.

Cite this article as: Mamta Mehra, Pramod, Neelu Gupta, Lokesh Sharma. Histopathological Patterns of Renal Tumours Seen in Nephrectomy Specimens: A Three Year Experience at a Tertiary Care Hospital in Western Part of Rajasthan. Int J Med Res Prof. 2016, 2(2); 221-24.