Case Report

Gliosarcoma: A Rare Variant of Glioblastoma Multiforme

Kirti Rathod^{1*}, Menka shah², Kalpesh Shah³, Monica Gupta⁴

¹Associate Professor, ²Professor & Head, ³Tutor, ⁴Professor, Department of Pathology, PS Medical College & Shree Krishna Hospital, HM Patel Centre for Medical Care & Education, Karamsad, Anand, Gujarat, INDIA.

Article History

Received: 11 Dec 2015 Revised: 14 Dec 2015 Accepted: 12 Mar 2016

*Correspondence to: Dr Kirti Rathod Dept. of Pathology PS Medical College Karamsad, Gujarat, kirtimr@charutarhealth.org

ABSTRACT

Gliosarcoma is biphasic intraaxial malignant neoplasm of the central nervous system and rare variant of Glioblastoma Multiforme (GBM). Gliosarcoma constitute approximately 2% of all glioblastoma multiforme. Here we present a case report of 32 year-old gentleman presented with a history of right-sided weakness and slurred speech. Brain imaging (CT scan and MRI) was suggestive of a right frontal mass lesion with contrast enhancement at the periphery. Histopathological diagnosis was gliosarcoma that was further confirmed by immunohistochemically.

KEYWORDS: Biphasic, Gliosarcoma, Glioblastoma Multiforme.

INTRODUCTION

Gliosarcoma is a rare variant of Glioblastoma Multiforme. Gliosarcoma corresponds histologically to WHO Grade IV astrocytoma. We present a case of gliosarcoma and review the literature of this uncommon clinical entity.

CASE REPORT

A 32 year-old gentleman presented with a history of right sided weakness and slurred of speech. On examination, he had right hemiparesis grade 4/5 and slurred speech.

Investigations

CT scan showed a left fronto-parietal isodense lesion with marked peripheral edema in the left frontal region; peripheral enhancement was noted after administration of contrast. On MRI the lesion was hypointense on T1-and hyperintense on T2-weighted images, and was irregularly enhancing with contrast. Total surgical excision was undertaken.

Histopathology

The histopathology examination revealed a malignant brain tumour presenting a biphasic tissue pattern with gliomatous and mesenchymal components. The glial component was similar to a glioblastoma with nuclear pleomorphism, high mitotic index, marked vascular proliferation and foci of necrosis (Fig 1) The mesenchymal component consists of areas with densely packed long bundles of spindle cells in a storiform pattern (Fig 2).

Reticulin stain positive in the sarcomatous component. Immunohistochemically, Gliomatous areas showed glialfibrillary acidic protein expression. The sarcomatous cells expressed vimentin.

DISCUSSION

Gliosarcomas constitute approximetely 2% of all glioblastomas^{1,2}. The age distribution is similar to that of the primary glioblastomas, with preferential manifestation between ages 40 and 60. Males are frequently affected. Gliosarcomas are usually located in the cerebrum, involving the temporal, frontal, parietal and occipital lobes in decreasing order of frequency.³

The clinical history is usually short. Most of patient present with seizures and paresis. At angiography, some gilosarcomas reveal mixed dural and pial vacular supply. CT scans often show the features of a diffusely infiltrating glioblastoma. In case of predominant sarcomatous components, the tumour appears as a well-demarcated hyperdense mass with homogenous contrastenhancement which may mimic a meningioma. Macroscopically the sarcomatous component produces a firm, often superficial, discrete mass in a lesion.

Histopathologically, Gliosarcomas are characterized by a biphasic pattern with areas of both glial and sarcomatous components⁴. The glial portion usually shows the typical features of a glioblastoma with a varying degree of anaplasia and GFAP expression. The sarcomatous areas often show the typical herringbone pattern of fibrosarcoma, with densely packed long bundles of spindle cells. Occasionaly, the histology resembles features of malignant fibrous a histiocytoma.^{2,5} For diagnosis purposes, the

demonstation of reticulin in the sarcomatous component and GFAP in the gliomatous portion is important⁶. Gliosarcoma may show a variety of additional lines of mesenchymal differentiation. Epithelial metaplasia with clusters of keratinizing stratified epithelium and adenoid

formation have been noted⁷.

Gliosarcoma show similar genetic aberrations to those occurring in glioblastomas. Clinical trials have failed to demonstrate a difference in outcomes for gliosarcoma and GBM.

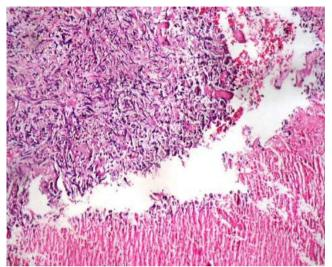

Fig 1: Microphotograph shows Gliomatous component. H & E, 10 x

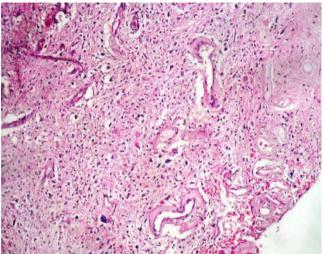

Fig 2: Microphotograph shows sarcomatous component. H & E, 10 x

REFERENCES

- 1. Feigin I, Gross SW .Sarcoma arising in glioblstoma of the brain. Am J Pathol 1955 31: 633-653.
- 2. Meise JM,Martz KL, Nelson JS Mixed glioblastoma multiforme and sarcoma. A clincopathologic study of 26 radiation therapy oncology group cases. Cancer 1991 67: 2342-2349.
- 3. Paul Kleihues and Webster K Cavenee ,Who Classification of Tumours of the Nervous System. 2000,42-
- 4. Stacey E. Millis, Darryl Carter, Joel K Greenson, Harold A Oberman. Sternberg' Diagnostic Surgical Pathology, 4th edition, 2004, 446.
- 5. Ng HK, Poon WS Gliosarcoma of the posterior fossa with features of a malignant fibrous histiocytoma. Cancer 1990 65: 1161-1166.
- 6. Meise JM, Ho KL, Nelson JS Gliosarcoma: a histologic and immunohistochemical reaffirmation. Mod Pathol 1990 3: 19-24.
- 7. Rosai and Ackerman's Surgical Pathology, Ninth edition, 2004, 2536-2537.

Source of Support: Nil.

Conflict of Interest: None Declared.

Copyright: © the author(s) and publisher. IJMRP is an official publication of Ibn Sina Academy of Medieval Medicine & Sciences, registered in 2001 under Indian Trusts Act, 1882.

This is an open access article distributed under the terms of the Creative Commons Attribution Non-commercial License, which permits unrestricted non-commercial use, distribution, and reproduction in any medium, provided the original work is properly cited.

Cite this article as: Kirti Rathod, Menka shah, Kalpesh Shah, Monica Gupta. Gliosarcoma: A Rare Variant of Glioblastoma Multiforme. Int J Med Res Prof. 2016, 2(2); 184-85.