

# **Tonsillar Actinomycosis with an Unusual Presentation**

## Dr. Al-Jeaid. Dhaifallah

Otolaryngology, Head & Neck Surgery Consultant, Al-Hada Armed Forces Hospital, Taif, Kingdom of Saudi Arabia.

### ABSTRACT

The presence of Actinomyces in tonsillar tissue and its association with tonsillar diseases have been investigated for many years. A 13-year-old female patient presented initially with history of fever and sore throat. She was diagnosed to have acute tonsillitis. Following the initial presentation, the patient continued to have frequent attacks of acute tonsillitis with high fever for five months duration. Then, the patient was admitted to the hospital as a case of acute tonsillitis with relapsing fever for investigation. The patient underwent tonsillectomy and the histopathological examination of the excised tonsills revealed characteristic colonies of actinomycetes. Post operatively the patient was treated with intravenous (I.V) penicillin for three weeks followed by oral penicillin for three months as advised by the hospital infectious disease (I.D) team and completely recovered.

## INTRODUCTION

Actinomycosis is a chronic suppurative inflammation caused by anaerobic, gram positive, branching, filamentous bacteria which is commensal organism in the oral cavity, <sup>1</sup> and tonsillar crypts.<sup>2</sup> Actinomycetes species exist in plaque deposits over the teeth and gingival crevices.<sup>2</sup>

According to limited studies, actinomycetes have a role in tonsillar hypertrophy as well as recurrent tonsillitis.<sup>3-6</sup> The presence of Actinomyces in tonsillar specimens has been identified since 1896,<sup>7</sup> and its incidence varied between 1.3% and 57% in the literature.<sup>8</sup>

The presence of Actinomyces in tonsillar tissue and its association with tonsillar diseases have been investigated for many years.<sup>8</sup> However; a definitive conclusion on this issue still has not been obtained.

Different studies showed that the percentage of tonsillectomy specimens with colonization of tonsillar crypts by Actinomyces varies between 6.7% and 35%.<sup>6,9,10</sup> The characteristic finding on histological examination of the tissue is an outer zone of granulation tissue and a central zone of necrosis containing many sulfur granules that represent microcolonies of actinomyces.<sup>11</sup> Actinomycosis infection of the head and neck, although fairly uncommon, represents an important entity because of its variable presentation that may mimic other common diseases, the difficulties involved in its diagnosis, and the long course of treatment mandatory to eradicate the disease.

Keywords: Actinomycosis, Tonsillitis, Histopathology.

\*Correspondence to: Dr. Al-Jeaid. Dhaifallah Otolaryngology, Head & Neck Surgery Consultant, Al-Hada Armed Forces Hospital, Taif, KSA.

#### Article History:

Received: 28-07-2018, Revised: 24-09-2018, Accepted: 19-11-2018

Access this article online	
Website: www.ijmrp.com	Quick Response code
DOI: 10.21276/ijmrp.2018.4.6.024	

This case highlights the clinical importance of the organism identification and the accurate diagnosis as treatment differs.

## CASE REPORT

A 13-year-old female patient with no previous medical problems, presented initially to the Otolaryngology, head & neck surgery clinic with history of fever and sore throat. She was diagnosed to have acute tonsillitis and treated with oral Augmentin for ten days. Following the initial presentation, the patient continued to have frequent attacks of acute tonsillitis with high fever for five months duration. Then, the patient was admitted to the hospital as a case of acute tonsillitis with relapsing fever for investigation. Complete blood count (CBC), serum electrolytes, renal and liver function tests all were within normal limits. Urine and stool analysis were unremarkable. Blood, urine, and stool cultures were negative.

Cytomegalovirus (CMV), Epstien-Bar virus (EBV), and Human immunodeficiency virus (HIV) serology tests all were negative. Chest x-ray and whole body computed tomography (C.T) scan were also negative.

The patient was given intravenous (I.V) cefuroxime for one week and she recovered fairly well. During the follow up period the patient continued to have on &off fever with sore throat so the decision was made to book the patient for tonsillectomy based on the history of recurrent acute tonsillitis and the suspicion of malignancy. The patient underwent tonsillectomy and the histopathological examination of the excised tonsils revealed characteristic colonies of actinomycetes (Figure 1). Post operatively the patient was treated with intravenous (I.V) penicillin for three weeks followed by oral penicillin for three months as advised by the hospital infectious disease (I.D) team. The patient recovered completely and she remained asymptomatic for one year follow up period.

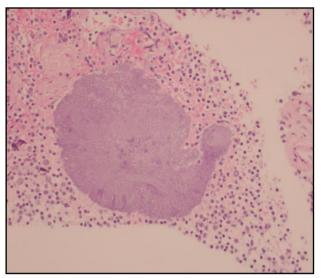

Figure 1: Hematoxylin and eosin-stained slide showing a characteristic large colony of actinomyces within a group of tonsillar lymphocytes. The actinomyces are sulphur color like hairy structure.

## DISCUSSION

In the present case, Actinomycosis was identified through histopathological examination as Actinomyces colonies can be easily detected with hematoxylin and eosin (H&E) staining.<sup>6</sup> The clinical differential diagnosis of Actinomycosis is usually quite difficult.<sup>12</sup>

Actinomycosis growth is very difficult even on appropriate anaerobic media, and therefore, culture of this organism is often impossible and had a number of false negative results.<sup>13</sup> Therefore, the histopathological identification of Actinomycosis had higher yield than culture.

The prevalence of Actinomyces in tonsils was reported to be as high as 57% in the literature.<sup>14</sup> Although, Actinomycosis is three times more common in males than females,<sup>15</sup> the present case is female. So, we should not exclude females from being a suspicious case of tonsillar Actinomycosis.

Actinomyces acts as a commensal organism and cannot penetrate healthy tissues to produce infection.<sup>16</sup> Bhargava et al (2001) indicated the possible role of actinomycosis in causing tonsillar hypertrophy suggesting that Actinomycosis infection of the tonsils may be an etiological factor for tonsillar hypertrophy.<sup>17</sup> While some other authors have not shown correlation between Actinomycosis and recurrent tonsillitis Suggesting that the organism as a saprophyte of the normal tonsils.<sup>2,18</sup>

The present case supports the idea that Actinomycosis has a significant role in tonsillar disease. The patient presented with very frequent attacks of acute tonsillitis not responding well to broad-spectrum antibiotics and required frequent hospital admissions, which raised the suspicion that the patient might harbour tonsillar

malignancy. However, generally speaking, the role of Actinomycosis in tonsillar diseases is not clearly understood. According to Patnayak et al (2012),<sup>19</sup> Actinomycosis can lead to massive tonsillar enlargement that mimic neoplasms. Therefore, increased awareness and high degree of suspicion are required regarding tonsillar Actinomycosis.

## CONCLUSION

The role of Actinomycosis in tonsillar disease is still a subject of debate in the literature. Therefore, further studies are required to understand the role of actinomycosis in tonsillar diseases.

## REFERENCES

1. Schwartz HC, Wilson MC, Cervicofacial actinomycosis following orthognathic surgery: report of 2 cases. J Oral Maxillofac Surg 2001; 59:447-9.

2. Aydin A, Erkilic S, Bayazit YA, Kocer NE, Ozer E, Kanlikama M: Relation actinomycosis and histopathological and clinical features of the palatine tonsils; a comparative study between adult and pediatric patients. Rev Laryngol Otol Rhinol 2005;126:95-98.

3. Ozgursoy OB, K emal O, Saatci MR, et al. Actinomycosis in the etiology of recurrent tonsillitis and obstructive tonsillar hypertrophy: answer from a histopathologic point of view. J Otolaryngol Head Neck Surg 2008; 37:865–9.

4. Pransky SM, F eldman JI, Kearns DB, et al. Actinomycosis in obstructive tonsillar hypertrophy and recurrent tonsillitis. Arch Otolaryngol Head Neck Surg1991; 117: 883–5.

5. Van Lierop AC, Prescott CA, Sinclair-Smith CC. An investigation of the significance of Actinomycosis in tonsil disease. Int J Pediatr Otorhinolaryngol 2007; 71:1883–8.

6. Gaffney R, Harrison M, Walsh M, Sweeney E, Cafferkey M. The incidence and role of actinomyces in recurrent acute tonsillitis. Clin Otolaryngol Allied Sci 1993; 18:268-71.

7. Pransky SM, Feldman JI, Kearns DB, Seid AB, Billman GF. Actinomyces in obstrutive tonsillar hypertrophy and recurrent tonsillitis. Arch Otolaryngol Head and Neck Surg 1991;117: 883-5.

8. Toh ST, Yuen HW, Goh YH. Actinomyces colonization of tonsils: a comparative study between patients with and without recurrent tonsillitis. J Laryngol Otol 2007; 121: 775-8.

9. Assimakopoulos D, Vafiadis M, Askitis P, Sivridis E, Skevas A. The incidence of Actinomyces israeli colonization in tonsillar tissue. A histopathological study. Rev Stomatol Chir Maxillofac 1992; 93:122-6.

 Mohamad I. Actinomyces in the tonsils: Hospital Universiti Sains Malaysia experience.Internet J Otorhinolaryngol 2009;8:1-4.
Mohanty S. Actinomycosis of faucial tonsil masquerading as oropharyngeal malignancy. Indian J Otolaryngol Head Neck Surg 2006; 58:82-4.

12. Morikawa I, Shin T, Watanabe H, Matsuo K, Yukizane K. Actinomycosis originating from palatine tonsil and its diagnosis. Otol Fukuoka 1985; 31:382-6.

13. Kaipuzha RR, Bakshi SS, Gopalakrishnan S, Govindarajan A. Actinomycotic infection of the tonsils: A case report and review of the literature. Int J Orofac Biol 2018; 2:31-3.

14. Turhan San, Emre Gurkan, Barış Erdoğan, Şeyma Ozkanlı. Does Actinomyces Have Any Role in Tonsillar Diseases in Children? İstanbul Med J 2014; 15: 209-12. 15. Acevedo F, Baudrand R, Letelier LM, Gaete P. Actinomycosis: a great pretender. Case reports of unusual presentations and a review of the literature. Int J Infect Dis 2008; 12: 358-62.

16. Nagler R, Peled M, Laufer D. Cervicofacial actinomycosis: A diagnostic challenge. Oral Surg Oral Med Oral Pathol Oral Radiol Endod 1997;83:652-6.

17. Bhargava D, Bhusnurmath B, Sundaram KR, Raman R, Al Okbi HM, Al Abri R, et al. Tonsillar actinomycosis: A clinicopathological study. Acta Trop 2001; 80:163-8.

18. Yadav SP, Chanda R, Gathwala G, Yadav RK. Actinomycosis of tonsil masquerading as tumour in a 12-year old child. Int J Pediatr Otorhinolaryngol 2002; 63:73-5.

19. Patnayak R, Jena A, Rukmangadha N, Chowhan AK, Phaneendra BV, Reddy MK, Sreenivas G. Reactive Actinomycotic tonsillar lesion. J Clin Sci Res 2012;2:39-41.

Source of Support: Nil.

Conflict of Interest: None Declared.

**Copyright:** © the author(s) and publisher. IJMRP is an official publication of Ibn Sina Academy of Medieval Medicine & Sciences, registered in 2001 under Indian Trusts Act, 1882.

This is an open access article distributed under the terms of the Creative Commons Attribution Non-commercial License, which permits unrestricted non-commercial use, distribution, and reproduction in any medium, provided the original work is properly cited.

**Cite this article as:** Dr. Al-Jeaid. Dhaifallah. Tonsillar Actinomycosis with an Unusual Presentation. Int J Med Res Prof. 2018 Nov; 4(6):118-20. DOI:10.21276/ijmrp.2018.4.6.024