International Journal of Medical Research Professionals P-ISSN: 2454-6356; E-ISSN: 2454-6364 DOI: 10.21276/ijmrp



# Joubert Syndrome Caused By Novel Mutation in ARMC9 with a Unique Ocular Finding: Case Report & Literature Review

Danya M. Alsarheed<sup>1\*</sup>, Mohammad A. Al-Muhaizea<sup>2</sup>

- 1\*Alfaisal University College of Medicine, Riyadh Saudi Arabia.
- <sup>2</sup>Alfaisal University College of Medicine, King Faisal Specialist Hospital & Research Centre, Riyadh Saudi Arabia.

#### ABSTRACT

Joubert Syndrome is autosomal- recessive disorder affecting the development and maturation of cerebellar vermis and some parts of the brain stem. The diagnosis is usually based on clinical, imaging and genetic testing. JS has diagnostic clinical features and they are (developmental delay, ataxia and hypotonia). In our patient, patient has a global developmental delay and ataxia which meets 2 of the diagnostic clinical features as well as the Molar tooth appearance on MRI. Furthermore, the patient has a unique presentation with asymmetric static ptosis. Genetically, homozygous variant in ARMC9 gene which has been recently described as a causative gene for JS. Asymmetrical ptosis seems to be a good clinical clue in cases of joubert syndrome secondary to mutations in ARMC9 gene

Key words: Joubert Syndrome, ARMC9 Gene, Ptosis.

### \*Correspondence to:

#### Danya M. Alsarheed,

Alfaisal University College of Medicine, Riyadh Saudi Arabia.

#### **Article History:**

Received: 06-01-2018, Revised: 03-02-2018, Accepted: 21-02-2018

Access this article online	
Website: www.ijmrp.com	Quick Response code
DOI: 10.21276/ijmrp.2018.4.2.054	

## INTRODUCTION

Joubert Syndrome (JS) was first described in 1969 by Dr. Marie Joubert et al. The patients she described were siblings from a large consanguineous French-Canadian family. JS has unique clinical and MRI features. Joubert Syndrome is autosomal-recessive disorder affecting the development and maturation of cerebellar vermis and some parts of the brain stem. Brain imaging (CT or MRI) shows the characteristic "molar tooth sign". Many case series were published highlighting the variable manifestations and genetics of this disorder. 1-4 In this report, we present a Saudi Arabian family with JS, having a novel mutation in ARMC9 gene and with a unique clinical presentation of unilateral static ptosis.

#### CASE REPORT

The patient was a 3 -year old boy, initially seen with developmental delay. There was a similarly affected sister aged 1 year. He was born through elective cesarean section due to premature rupture of membrane at 35 weeks gestation. No significant perinatal problems were reported. At the age of 3 months, the mother noticed asymmetry of the upper eye lids with ptosis on the right. Developmentally, he started to sit and rollover at age 18 months. He walked after the age of 2 years. Once he started walking, the mother noticed ataxic gait with frequent falls. At 3, he could use spoon and cup with difficulty due to coordination. He was described as hyperactive boy. His language

was delayed. At age 3, he was saying only single words but no sentences. He obeyed simple commands. His hearing was normal. He was noted to have ptosis on right eye more obvious upon waking up. Parents are second- degree cousins.

On examination at age 3, Head circumference was 52 cm on the 95th percentile. He was hyperactive. He had right eye fixed, nonfatigable ptosis [figure 1]. Extraocular movements were intact. No facial asymmetry. The tongue and uvula were midlines. Muscle tone, power and reflexes were normal. Plantars were down going bilaterally. He had dysmetria of bilateral upper limbs and ataxic, wide-based gait. The back exam was normal. General examination was otherwise normal.

CBC, renal, bone and hepatic profiles were unremarkable.

Brain imaging (MRI) showed characteristic molar tooth sign of Joubert syndrome (figure 2).

At age 5, his motor skills slowly improved but his ptosis was the same. It was not affecting vision and therefore no surgical repair was attempted.

## Genetic testing:

Whole exome testing showed a novel homozygous variant of ARMC9 (ARMC9: NM\_001291656:exon17:c.1559C>T:p.P520L). The affected sister was homozygous and both parents were heterozygous for the same mutation. The above variant scored PM2 (absent from >7,000 Saudi controls) and PP3 (predicted to be pathogenic by SIFT, PolyPhen and CADD).

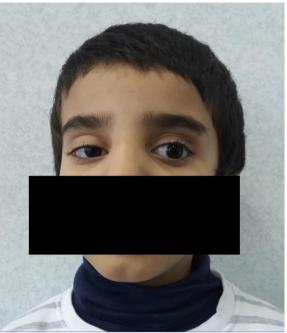

Fig 1: Showing asymmetric ptosis worse on right side

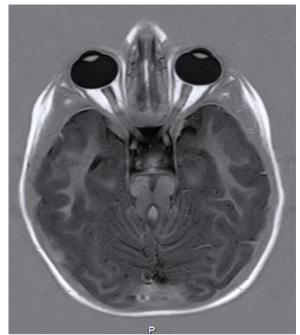

Fig 2: (MRI) of brain showing mild superior vermis/ cerebellum atrophy "molar tooth sign".

Table 1: Clinical features of JS

Table 1: Clinical features of JS		
Clinical features of Joubert Syndrome		
CNS manifestations	Ptosis, Ataxia, Epilepsy, Autism, Language and speech delay, Motor skills delay Congenital	
Eye abnormalities	Oculomotor apraxia, Retinal dystrophy, Coloboma, Nystagmus, Strabismus	
Renal manifestations	Renal cyst, Nephrolithiasis, Chronic renal disease	
Hepatic manifestations	hepatic fibrosis	
Respiratory manifestations	Sleep apnea, Hyperpnea	
Facial dysmorphism	Low set ear, Broad nasal bridge, Rounded eyebrows	
Skeletal abnormalities	Scoliosis	

## **DISCUSSION**

Joubert syndrome is a rare disorder worldwide. It's estimated incidence is 1:80.000 live births [9] The diagnosis is usually based on clinical and imaging criteria.2,5 The most common features in Joubert syndrome are developmental delay, ataxia and hypotonia.<sup>1-9</sup> Table 1 summarizes the clinical features of JS. However the genetic causes of JS continue to expand, with no clear genotype-phenotype correlation that may guide genetic testing. In our case, the patient has a global developmental delay and ataxia which meets 2 of the diagnostic clinical features as well as the Molar tooth appearance on MRI. Furthermore, the patient has a unique presentation with asymmetric static ptosis. (Fig 2) Genetically, he has a homozygous variant in ARMC9 gene which has been recently described as a causative gene for JS. 10,11 The ptosis seems a consistent finding in most of the reported cases of ARMC9 associated JS.11 This is an important clue for the clinician to pursue direct gene sequencing. It's notable also that our patient and the reported cases did not manifest so far renal disease.

## CONCLUSION

Asymmetrical ptosis seems to be a good clinical clue in cases of Joubert syndrome secondary to mutations in ARMC9 gene. Based on our literature review this finding seems to be consistence in most reported cases so far.

## **REFERENCES**

- 1. Ozonoff, S., et al., Autism and autistic behavior in Joubert syndrome. J Child Neurol, 1999. 14(10): p. 636-41.
- 2. Maria, B.L., et al., Clinical features and revised diagnostic criteria in Joubert syndrome. J Child Neurol, 1999. 14(9): p. 583-90; discussion 590-1.
- 3. Parisi, M.A., Clinical and molecular features of Joubert syndrome and related disorders. Am J Med Genet C Semin Med Genet, 2009. 151C(4): p. 326-40.
- 4. Doherty, D., Joubert syndrome: insights into brain development, cilium biology, and complex disease. Semin Pediatr Neurol, 2009. 16(3): p. 143-54.

- 5. Brancati, F., B. Dallapiccola, and E.M. Valente, Joubert Syndrome and related disorders. Orphanet J Rare Dis. 5: p. 20.
- 6. Poretti, A., et al., Joubert syndrome and related disorders: spectrum of neuroimaging findings in 75 patients. AJNR Am J Neuroradiol. 32(8): p. 1459-63.
- 7. Sattar, S. and J.G. Gleeson, The ciliopathies in neuronal development: a clinical approach to investigation of Joubert syndrome and Joubert syndrome-related disorders. Dev Med Child Neurol. 53(9): p. 793-8.
- 8. Elhassanien, A.F. and H.A. Alghaiaty, Joubert syndrome: Clinical and radiological characteristics of nine patients. Ann Indian Acad Neurol. 16(2): p. 239-44.
- 9. Ling, J., et al., An abnormal ocular motor manifestation of Joubert syndrome. J Aapos. 21(1): p. 75-77.
- 10. Van JC, Rusterholz TD et al. (2017). Mutations in ARMC9, which Encodes a Basal Body Protein, Cause Joubert Syndrome in Humans and Ciliopathy Phenotypes in Zebrafish. Am J Hum Genet. 2017 Jul 6;101(1):23-36. doi: 10.1016/j.ajhg.2017.05.010. Epub 2017 Jun 15.

11. Kar, A., Phadke, S. R., Das, A., & Dalal, A. (2018, January). Whole exome sequencing reveals a mutation in ARMC9 as a cause of mental retardation, ptosis, and polydactyly. Am J Med Genet A. 2018 Jan; 176(1):34-40.

Source of Support: Nil. Conflict of Interest: None Declared.

**Copyright:** © the author(s) and publisher. IJMRP is an official publication of Ibn Sina Academy of Medieval Medicine & Sciences, registered in 2001 under Indian Trusts Act, 1882.

This is an open access article distributed under the terms of the Creative Commons Attribution Non-commercial License, which permits unrestricted non-commercial use, distribution, and reproduction in any medium, provided the original work is properly cited.

**Cite this article as:** Danya M. Alsarheed, Mohammad A. Al-Muhaizea. Joubert Syndrome Caused By Novel Mutation in ARMC9 with a Unique Ocular Finding: Case Report & Literature Review. Int J Med Res Prof. 2018 Mar; 4(2):243-45. DOI:10.21276/ijmrp.2018.4.2.054