International Journal of Medical Research Professionals P-ISSN: 2454-6356; E-ISSN: 2454-6364 DOI: 10.21276/ijmrp



Eruptive Collagenomas: A Case Report and Review of Literature

Ibtihal Malawi¹, Khalid Al Hawsawi², Samah AlQurashi³, Rasha Assiri⁴, Ahlam Alzahrani⁴

¹MD, General Practitioner, ²MD, Dermatology Consultant, ⁴MD, Dermatology Resident, King Abdul Aziz Hospital, Makkah, Saudi Arabia.

³MD, Medical Intern, Umm AL Qura University, Makkah, Saudi Arabia.

ABSTRACT

Collagenoma or connective tissue nevus is hamartomatous lesion that mainly consists of dermal collagen. Collagenomas are classified into hereditary and acquired Eruptive collagenomas. collagenomas are collagenomas that are characterized by the sudden appearance of raised, cutaneous, firm, white-to-skin-colored papules or nodules. Here in; we report a 35-year- old female presented with 8 months history of asymptomatic slowly progressive skin lesions. Past medical history, drug history and review of systems were all unremarkable. Her parents are nonconsanguineous and no similar case in the family. Skin examination revealed multiple non scaly whitish papules scattered on her abdomen, chest wall and back. Skin biopsy showed increased dermal collagen bundles. Bone scan of long bones was normal. Cardiologist consultation revealed no cardiac disease. Based on the above features, a diagnosis of eruptive collagenomas was made. Patient was reassured and put under periodic follow up.

Keywords: Collagenoma, Connective Tissue Nevus.

*Correspondence to:

Khalid Al Hawsawi, House # 4148, AL-Takassosi district, Branch # 6134, Unit # 1 Makkah 24323, Saudi Arabia.

Article History:

Received: 17-12-2017, Revised: 10-01-2018, Accepted: 29-01-2018

Access this article online	
Website: www.ijmrp.com	Quick Response code
DOI: 10.21276/ijmrp.2018.4.1.100	

INTRODUCTION

Collagenomas, or connective tissue nevus is a rare hamartomatous lesions in which the collagen will be the predominant element of that lesion. There are two forms, inherited and acquired. Inherited collagenomas are autosomal dominant.¹⁻³ They include, familial cutaneous collagenomas, dermatofibrosis lenticularis disseminate (Buscke Ollendorf syndrome), shagreen patch (tuberous sclerosis).

Collagenomas have been associated with multiple endocrine neoplasia type 1 and pseudo-Hurler polydystrophy (mucolipidosis III). As in Proteus syndrome, collagenomas of mucolipidosis III are often acral, sometimes of the plantar cerebriform type. Plantar collagenomas can occur in the absence of the Proteus syndrome. Many of the cutaneous lesions in Buschke–Ollendorf syndrome tend to have increased elastic fibers, but some appear to be primarily collagenous.

The acquired collagenomas include eruptive collagenoma and isolated collagenoma. *Fibroblastic connective tissue nevus* is a recently delineated variant that presents as a solitary, slowly growing, asymptomatic, firm plaque or nodule.⁵

The pathogenesis of collagenomas is still unknown. The defect seems to be a reduced production of collagenase in that location and therefore a decreased local degradation of collagen.²

Collagenoma consists almost exclusively of type I collagen.¹ Connective tissue nevi are firm, solitary or multiple, skin-colored papule, nodules or pluqes that usually present at birth or during childhood. Collagenomas in most cases are asymptomatic. However, some patients with collagenomas have tenderness or pruritus.⁴

CASE REPORT

A 35-year- old female presented with 8 months history of asymptomatic slowly progressive skin lesions. Past medical history, drug history and review of systems were all unremarkable. Her parents are non-consanguineous and no similar case in the family.

Skin examination revealed multiple non scaly whitish papules scattered on her abdomen, chest wall and back (figure 1). Hairs, nails, and mucus membranes were all normal. Skin biopsy showed increased dermal collagen bundles (figure 2). Bone scan of long bones was normal. Cardiologist consultation revealed no cardiac disease.

Based on the above clinical and histopathologic features, a diagnosis of eruptive collangeomas was made. Patient was reassured and put under periodic follow up.

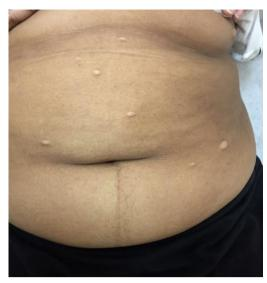

Fig 1: Multiple soft small non scaly white papules scattered on the abdomen

DISCUSSION

Connective-tissue nevi are hamartomas rather than neoplasm in the dermis that consist of collagen, elastin or proteoglycans. Collagenoma is a form of connective-tissue nevus that is composed primarily of collagen.

Eruptive collagenomas are characterized by the sudden appearance of raised, cutaneous, firm, white-to-skin-colored papules or nodules without any associated systemic findings. The lesions vary in size but that are usually less than 1 cm.3 The age of onset is usually during childhood but, like our case, the age of onset has been reported in the later years of life.2,4 Rapidly growing eruptive collagenomas have been reported in pregnancy.4 The main differential diagnosis in our patient includes Familial cutaneous collagenomas (FCC). FCC is characterized by the development of asymptomatic nodules that are symmetrically distributed on the upper trunk, most commonly in second and third decades of life. It could be associated with possible cardiac findings, such as progressive cardiomyopathy or conduction defects., However, our patient has no cardiac defects. Another important differential diagnosis in our patient is Buscke Ollendorf syndrome (BOS). Although elastomas are more common than collagenomas in BOS, the bone scanning in our patient did not show osteopoikilosis, moreover, the collagenomas of BOS usually begin in early age of life.5,6

Collagenomas are generally asymptomatic and not usually of cosmetic significance. Surgical excision is necessary only if the patient needs it for cosmetic reasons.²

One case report has described a linear nodular collagenoma treated successfully with intralesional triamcinolone. 1,3

REFERENCES

1. Ping Gao, Lili Jing, Hai Huang, Cuiping Zhang and Junmei Hao. A case of eruptive collagenoma occurring in esophagus and intestine. Diagnostic Pathology 2017; 12:30

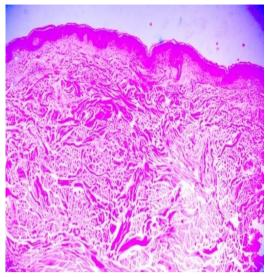

Fig 2: Histopathology of the skin biopsy showing increased dermal collagen bundles.

- 2. Heinz H. Kutzner, Hideko Kamino, Vijaya B. Reddy, John Pui. Fibrous and fibrohistiocytic proliferations of the skin and tendons. In: Bolognia JL, Schaffer JV, Cerroni L. Dermatology 4rd edn. Phladelphia: Elsevier-Saunders, 2018: 2068-2085.
- 3. Reena Sharma, Prashant Verma, Archana Singal, Sonal Sharma. Eruptive Collagenoma IJDVL2013;79(2):256-258
- 4. Priya Batra, Aaron Loyd, Rishi Patel, Ruth Walters, Jennifer A Stein. Eruptive collagenomas.Dermatology Online Journal2010;16(11):3
- 5. S de Feraudy, CDM Fletcher: Fibroblastic connective tissue nevus. A rare cutaneous lesion analyzed in a series of 25 cases. Am J Surg Patho 2012;36:1509-1515
- 6. J Hellemans, O Preobrazhenska, A Willaert, et al. Loss-offunction mutations in LEMD3 result in osteopoikilosis, Buschke-Ollendorff syndrome and melorheostosis. Nat Genet2004:36:1213-1218.

Source of Support: Nil.

Conflict of Interest: None Declared.

Copyright: © the author(s) and publisher. IJMRP is an official publication of Ibn Sina Academy of Medieval Medicine & Sciences, registered in 2001 under Indian Trusts Act, 1882.

This is an open access article distributed under the terms of the Creative Commons Attribution Non-commercial License, which permits unrestricted non-commercial use, distribution, and reproduction in any medium, provided the original work is properly cited.

Cite this article as: Ibtihal Malawi, Khalid Al Hawsawi, Samah AlQurashi, Rasha Assiri, Ahlam Alzahrani. Eruptive Collagenomas: A Case Report and Review of Literature. Int J Med Res Prof. 2018 Jan; 4(1):477-78.DOI:10.21276/ijmrp.2018.4.1.100