

Role of ARFI Elastography in Assessment of Differences in Quantitative Placental Elasticity in Normal Versus Intra Uterine Growth Retarded Pregnancies

Abhishek Aggarwal¹, Reeti Mehra^{2*}, Arti Sharma³

¹Associate Professor, Department of Radiology,

Teerthanker Mahaveer Medical College & Research Centre, Moradabad, Uttar Pradesh, India.

^{2*}Associate Professor, Department of OBG, Government Medical College & Hospital, Chandigarh, India.

³Professor, Department of OBG,

Teerthanker Mahaveer Medical College & Research Centre, Moradabad, Uttar Pradesh, India.

ABSTRACT

Objective: This study is aimed at comparing quantitative elasticity of placenta using acoustic radiation force impulse (ARFI) elastography in normal versus intra uterine growth retarded pregnancies.

Materials and Methods: Seventy healthy pregnant women at gestation age of 25-40 weeks with singleton fetus were evaluated in this study. The study sample comprised fifty three normal and seventeen pregnancies with growth retarded fetuses. ARFI elastography was used for quantitative evaluation of placental stiffness via Placental shear wave velocity (SWV) measurements and values were compared between the two groups.

Results: Higher placental minimum, maximum and mean SWV measurements, were seen in the pregnancies with growth retardation compared to the normal ones [0.94, 0.66], [4.20, 3.60], and [2.37 \pm 0.5, 1.70 \pm 0.3;], respectively [*p* = 0.010]

Conclusion: Placental elasticity assessed quantitatively using

ARFI elastography is lower in intra uterine growth retarded pregnancies versus normal pregnancies.

Keywords: Acoustic Radiation Force Impulse Elastography, Intra Uterine Growth Retardation, Placental Stiffness.

*Correspondence to: Dr. Reeti Mehra, Associate Professor, Department of OBG, GMCH, Chandigarh, India. Article History: Received: 05-12-2017, Revised: 29-12-2017, Accepted: 22-01-2018

Access this article online	
Website:	Quick Response code
www.ijmrp.com	
DOI: 10.21276/ijmrp.2018.4.1.093	

INTRODUCTION

Placental tissue has rapid growth and differentiation providing communication between mother and fetus. It comprises of maternal and fetal components. Abnormalities and pathologies of placenta are of immense importance as they can compromise fetoplacental and maternal placental circulation and hence fetal growth and outcome. Ultrasound and color doppler can provide information regarding placental abnormalities including its development, positioning, vasculature but this does not cover placental functioning adequately.¹

Elastography can evaluate soft tissue stiffness non-invasively.² The use of elastography has been extensive in characterizing breast, prostate, thyroid lesions, in quantification of hepatic fibrosis and has been introduced in other areas as well.³⁻¹⁰

Acoustic radiation force impulse (ARFI) has been transpiring above manual compression for elastography.¹¹⁻¹³ ARFI includes virtual touch tissue imaging (VTI) and virtual touch tissue quantification (VTQ). VTQ can provide shear wave velocity (SWV) corresponding to tissue stiffness.¹⁴ ARFI scores over manual compression elastography being repeatable, less subjective and more operator-independent.

This study aimed to assess role of ARFI elastography in quantitative evaluation of placental elasticity in pregnant women and to determine its correlation with fetal growth, development and outcome.

MATERIALS AND METHODS

Cases

The study conducted was a prospective one duly permitted by the institutional Ethical Committee and informed written consent was obtained from all participants. The study was conducted on 70 pregnant women between 25 to 40 weeks duration of gestation. The mean participants were 18-35 years of age (Mean 23 years, standard deviation [SD]- 4 years), coming to the antenatal outpatient clinic from July 2017 to November 2017. Only singleton pregnancies were included. Pregnancies with diseases like diabetes, pre eclampsia or any fetal abnormality which could

have a bearing on fetal growth were excluded. Placentae at deep posterior location (8 cm or more) were excluded (maximum penetration depth being 8 cm). Fetal growth / weight chart by Doubilet et al¹⁵ was used for characterization of fetal growth retardation. Taking fetal weight less than 10th percentile for that gestation age as cut off, 17 out of 70 cases were diagnosed with fetal growth retardation.

Imaging Technique and Analysis

B-mode US, Doppler US and ARFI elastography were carried in supine position using Acuson S2000[™] (Siemens, Erlangen, Germany) provided with the curvilinear probe (6C1 HD 2.0-4.5 MHz). Five samples each were taken from center and edge of placenta avoiding cord insertion site. (Fig 1) Patient had to hold breath for duration of less than 5 seconds at end inspiration. The ROI was kept at 1x0.5 cm .Shear wave velocity (Vs) was estimated at five ROIs each at centre and edge of placentas. The mean SWV (mean SWV) values were recorded.

To analyze relation between placental stiffness and birth weight, linear regression analysis of correlations between Vs values and values from SD of birth weight (Z score) was done. Z score estimation was based on estimated birth weight values by Doubilet et al.¹⁵

Statistical Analysis

SAS EG 16.0 (Statistical Analysis Software Enterprise Guide) was used for statistical analysis. Box plot analysis and t-test were used to compare and analyse values from two groups.

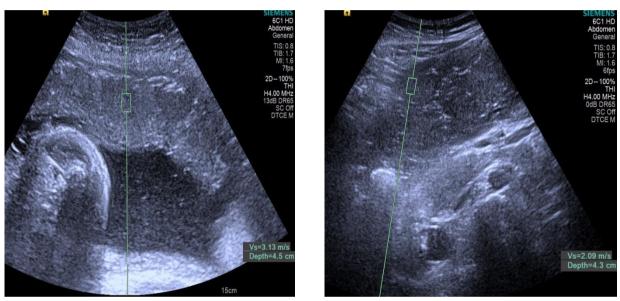

Fig 1: Showing SWV measurement of placenta.

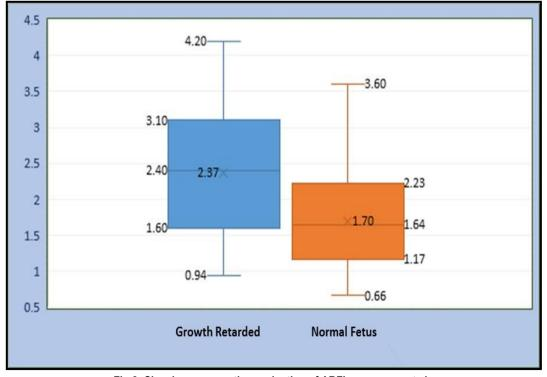

Fig 2: Showing comparative evaluation of ARFI measurements in normal versus growth retarded pregnancies

RESULTS

Mean Vs values from ROIs placed in central and marginal location were not significantly indifferent in either group. In the FGR cases, minimum maximum and mean Vs values were higher compared to the normal ones (Fig. 2). p value <0.05 by two tailed test was considered statistically significant.

DISCUSSION

Evaluation of placental morphology and functioning antenatally is indispensible owing to the onus it has on fetal growth. Evaluation of tissue elasticity can give quantitative information of its functioning. ARFI generates a shear wave that propagating through the tissue under evaluation can give quantitative analysis of its elasticity via Vs values. ARFI besides being objective, reproducible can be implemented in the same appointment for sonographic fetal evaluation.

Studies on placental elasticity are limited. Sugitani et al¹⁶ conducted an ex-vivo study using ARFI elastography that reported higher SWV values in the pregnancies culminating to growth retarded fetuses. Z Yamanka et al¹⁷ established positive correlation between placental stiffness and fetal growth. Arioz Habibi H et al¹⁸ and Durhan G et al¹⁹ reported stiffer placentas in Intra uterine growth retarded pregnancies.

In our study no significant differences were appreciable in Vs measurements in central or marginal locations in FGR cases as well as normal cases. Similar results were shown by Li WJ et al.⁹ Studies base on strain elastography and SWV measurements have found stiffer placentas in pregnant women with pre-eclampsia^{20,21} and in cases having anomalies of fetus.²²

A relatively small sample size is one of the limitations of our study. Limited depth of evaluation disabled evaluation of 8 cm or deeper posterior placentas. Long duration and high power of ARFI pulse poses risk of thermal and mechanical damage to tissues. Studies²³⁻²⁵ however have demonstrated Thermal Index (T I) and mechanical Index (M I) associated with ARFI to be in safe limits as per Food and Drug Administration (FDA) standards.

In conclusion, placentas were found to be stiffer in cases of fetal growth retardation in comparison to normal patients. ARFI elastography hence can provide a convenient, objective, safe method for placental elasticity evaluation.

REFERENCES

1. Size Wu, Ruixia Nan et al. Measurement of elasticity of normal placenta using the Virtual Touch quantification technique. Ultrasonography 2016;35:253-257

2. Zhi H, Ou B, Xiao XY, Peng YL, Wang Y, Liu LS, et al. Ultrasound elastography of breast lesions in Chinese women: a multicenter study in China. Clin Breast Cancer. 2013; 13:392–400. 3. Shiina T, Nightingale KR, Palmeri ML, Hall TJ, Bamber JC, Barr RG, et al. WFUMB guidelines and recommendations for clinical use of ultrasound elastography: Part 1: basic principles and terminology. Ultrasound Med Biol 2015; 41:1126-47.

4. Doherty JR, Trahey GE, Nightingale KR, Palmeri ML. Acoustic radiation force elasticity imaging in diagnostic ultrasound. IEEE Trans Ultrason Ferroelectr Freq Control 2013; 60:685-701.

5. Lubinski MA, Emelianov SY, O'Donnell M. Speckle tracking methods for ultrasonic elasticity imaging using short time correlation. IEEE Trans Ultrason Ferroelectr Freq Control 1999; 46:82-96.

6. Golatta M, Schweitzer-Martin M, Harcos A, Schott S, Junkermann H, Rauch G, et al. Normal breast tissue stiffness measured by a new ultrasound technique: virtual touch tissue imaging quantification (VTIQ). Eur J Radiol 2013; 82:e676-e679.

7. Fontanilla T, Canas T, Macia A, Alfageme M, Gutierrez Junquera C, Malalana A, et al. Normal values of liver shear wave velocity in healthy children assessed by acoustic radiation force impulse imaging using a convex probe and a linear probe. Ultrasound Med Biol 2014; 40:470-477.

8. Xie J, Zou L, Yao M, Xu G, Zhao L, Xu H, et al. A preliminary investigation of normal pancreas and acute pancreatitis elasticity using virtual touch tissue quantification (VTQ) imaging. Med Sci Monit 2015; 21:1693-1699.

9. Li WJ, Wei ZT, Yan RL, Zhang YL. Detection of placenta elasticity modulus by quantitative real-time shear wave imaging. Clin Exp Obstet Gynecol 2012; 39:470-473.

10. Soliman AA, Wojcinski S, Degenhardt F. Ultrasonographic examination of the endometrium and myometrium using acoustic radiation force impulse (ARFI) imaging technology: an initial experience with a new method. Clin Hemorheol Microcirc 2015; 59:235-243.

11. Goddi A, Bonardi M, Alessi S. Breast elastography: a literature review. J Ultrasound. 2012; 15:192–198.

12. Kuroda H, Kakisaka K, Oikawa T, Onodera M, Miyamoto Y, Sawara K, et al. Liver stiffness measured by acoustic radiation force impulse elastography reflects the severity of liver damage and prognosis in patients with acute liver failure. Hepatol Res. 2015; 45:571–577.

13. Calvete AC, Mestre JD, Gonzalez JM, Martinez ES, Sala BT, Zambudio AR. Acoustic radiation force impulse imaging for evaluation of the thyroid gland. J Ultrasound Med. 2014; 33:1031–1040.

14. Göya C, Hamidi C, Okur MH, Içer M, Ogğuz A, Hattapogğlu S, et al. The utility of acoustic radiation force impulse imaging in diagnosing acute appendicitis and staging its severity. Diagn Interv Radiol. 2014; 20:453–458.

15. Doubilet PM, Benson CB, Nadel AS, Ringer SA, Improved birth weight table for neonates developed from gestation dated by early sonography .J Ultrasound Med 1997; 16: 241-49.

16. Sugitani M, Fujita Y, Yumoto Y, Fukushima K, Takeuchi T, Shimokawa M, et al. A new method for measurement of placental elasticity: acoustic radiation force impulse imaging. Placenta. 2013; 34:1009–1013.

17. Z Yamanka, T Hassegawa, N Kuji, M Natori, H Notake, Toru sasaki et al Relationship between fetal growth restriction and elasticity of placental tissue evaluated by ultrasound . Placenta 2016: 46; 104-5.

18. Arioz Habibi H, Alici Davutoglu E, Kandemirli SG, Aslan M, Ozel A, Kalyoncu Ucar A, Zeytun P, Madazli R, Adaletli I. n vivo assessment of placental elasticity in intrauterine growth restriction by shear-wave elastography. Eur J Radiol. 2017 Dec;97:16-20. doi: 10.1016/j.ejrad.2017.10.007. Epub 2017 Oct 8.

19. Durhan G, Ünverdi H, Deveci C, Büyükşireci M, Karakaya J, Değirmenci T, et al. Placental Elasticity and Histopathological Findings in Normal and Intra-Uterine Growth Restriction Pregnancies Assessed with Strain Elastography in Ex Vivo Placenta. Ultrasound Med Biol. 2017 Jan; 43(1):111-118.

20. Cimsit C, Yoldemir T, Akpinar IN. Shear wave elastography in placental dysfunction: comparison of elasticity values in normal

and preeclamptic pregnancies in the second trimester. J Ultrasound Med. 2015; 34:151–159.

21. Cimsit C, Yoldemir T, Akpinar IN. Strain elastography in placental dysfunction: placental elasticity differences in normal and preeclamptic pregnancies in the second trimester. Arch Gynecol Obstet. 2015; 291:811–817.

22. Alan B, Göya C, Tunç S, Teke M, Hattapoğlu S. Assessment of placental stiffness using acoustic radiation force impulse elastography in pregnant women with fetal anomalies. Korean J Radiol. 2016; 17:218–223.

23. Fahey BJ, Nightingale KR, Nelson RC, Palmeri ML, Trashey GE.Acoustic radiation force impulse imaging of the abdomen:demonstration of feasibility and utility.Ultrasound Med Biol 2005; 31:1185-98.

24. Herman BA, Harris GR, Models and regulatory considerations for transient temperature rise during diagnostic ultrasound pulses. Ultrasound Med Biol 2002; 28:1217-25.

25. Palmeri ML, Frinkley KD, Nightingale KR .Experimental studies of the thermal effects associated with radiation force imaging of soft tissue. Ultrason Imaging 2004; 26:100-14.

Source of Support: Nil.

Conflict of Interest: None Declared.

Copyright: © the author(s) and publisher. IJMRP is an official publication of Ibn Sina Academy of Medieval Medicine & Sciences, registered in 2001 under Indian Trusts Act, 1882.

This is an open access article distributed under the terms of the Creative Commons Attribution Non-commercial License, which permits unrestricted non-commercial use, distribution, and reproduction in any medium, provided the original work is properly cited.

Cite this article as: Abhishek Aggarwal, Reeti Mehra, Arti Sharma. Role of ARFI Elastography in Assessment of Differences in Quantitative Placental Elasticity in Normal Versus Intra Uterine Growth Retarded Pregnancies. Int J Med Res Prof. 2018 Jan; 4(1):449-52. DOI:10.21276/ijmrp.2018.4.1.093