

Spinal Cord Arteriovenous Malformation: Presenting As Relapsing Paraplegia

V R Rajendran^{1*}, K G Sajeeth Kumar², Sherinas.Rehiman³, Arathi Narayanan⁴, Mridul Kumar⁵

^{1*}Professor and Head, ³Senior Resident,

Department of Radiology, Government Medical College, Kozhikode, Kerala, India. ²Professor, ⁵Associate Professor,

Department of General Medicine, Government Medical College, Kozhikode, Kerala, India.

⁴Assistant Professor, Department of General Medicine, Government Medical College, Alappuzha, Kerala, India.

ABSTRACT

Spinal arteriovenous malformations are rare cause of spinal cord syndromes. It is important in identifying them early as it is a potentially treatable cause. The clinical and radiological features may mimic demyelination. But steroids worsen the symptoms as opposed to demyelinating illnesses. We describe the case of a middle aged man presenting with the relapsing paraplegia.

Key Words: AV Malformation, Spinal Cord, Relapsing Paraplegia, FIESTA Sequence, CT Angiogram.

*Correspondence to:

Dr V R Rajendran,

Professor and HOD, Department of Radiology, Government Medical College, Kozhikode, Kerala, India.

Article History:

Received: 22-03-2017, Revised: 19-04-2017, Accepted: 11-06-2017

Access this article online	
Quick Response code	
252568	

INTRODUCTION

A 44 year old male belonging to a tribal family, who is a manual labourer by profession, presented with complaints of insidious onset weakness of left lower limb with thinning of the limb and ascending sensory symptoms. 5 months later he noticed weakness and numbness of the right lower limb as well. For the last 3 months he has incomplete bladder evacuation and is constipated.

He was treated from elsewhere as demyelination, but symptoms worsened with steroids. 10 years back, he had an abrupt onset of weakness of both the lower limbs that improved in one month time. His treatment records showed that it was also treated as demyelination. Physical examination showed wasting of the left lower limb with a power of grade 3 MRCC, hypotonia and hyporeflexia. His right lower limb was spastic with hyperreflexia and a power of MRCC grade 4. These features pointed to relapsing paraparesis in a middle aged man.

However the clinical picture did not correlate with a demyelinating illness as there was extensive lower motor neuron sign in one lower limb and upper motor neuron sign in the other limb. This along with the history of worsening with steroids raised the suspicion of dural arterio venous fistula. MRI with FIESTA sequence was taken that showed spinal cord as well as dural arteriovenous malformations. The feeding vessels were delineated with a CT angiogram.

DISCUSSION

Vascular malformations of the dura and the spinal cord are treatable causes of progressive myelopathy. They are rare and underdiagnosed entities, which, if not treated properly, can lead to considerable morbidity with progressive cord symptoms.¹

There are 3 types of spinal vascular malformations- Extra dural, Dural and Intra dural.²⁻⁶ The intradural malformations can be separated into perimedullary fistulas and real intramedullary arteriovenous malformations (AVM). Intradural AVMs are supplied by spinal cord supplying arteries, whereas dural malformations are supplied by meningeal arteries as branches of the radicular artery.3,6 80 percent of all spinal AVMs are dural fistulas. In contrast to the probably inborn perimedullary fistulas, dural AV fistulas are most likely acquired.5,6 The fistula itself is located in the dural layer near the penetration point of the nerve root. Venous drainage runs along the spinal cord veins on the surface of the cord, because the local radicular venous drainage is missing. The high venous pressure is presumed to be the cause of clinical symptoms.^{2,3,5,7} Patients usually present with slowly progressive myelopathy and/or radiculopathy, with attacks of sudden or fluctuating deterioration upto the transverse lesion.4,6,8,9 Most dural AV fistulas are located below the mid thoracic level, usually consisting of a connection between a radicular feeding artery and the dural veins.10

The typical presentation is that of a middle aged man presenting with progressive myelopathy that worsens slowly or intermittently. It may have periods of remissions resembling multiple sclerosis. Acute deterioration is due to hemorrhage into the spinal cord.

Other symptoms suggestive of dural AV malformation are intermittent claudication and symptoms that change with posture.¹⁰

Classical syndrome of intra medullary AV malformation is a progressive thoracic myelopathy with paraparesis developing over weeks to months. The pathological feature is the presence of thick hyalinized vessel within the cord (Foix- Alajouanine syndrome).¹⁰

SPINAL VASCULAR MALFORMATIONS

- 1. Dural AVF
- 2. Perimedullary/cord AVF
- 3. Cavernous angioma
- 4. AVM

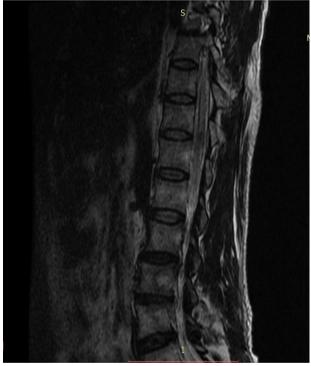

Fig 1: Sagittal T2 weighted image showing- T2 hyperintense signal involving lower dorsal cord upto conus. Foci of T2 hypointensity also noted.

DIFFERENCE BETWEEN SPINAL AVM AND AVF

Spinal AVM	Spinal AVF
20%	80%
Young age	Old age
Congenital	Acquired
Nidus	No Nidus

Spinal bruit is infrequent and should be sought after making the patient exert. High resolution MRI may detect some AVMs. Definitive diagnosis requires a spinal angiography. The treatment consists of intra dural interruption of the draining vein with coagulation or excision of the dural fistula. Alternatively, endovascular treatment with liquid embolic material may be attempted.¹¹⁻¹⁵

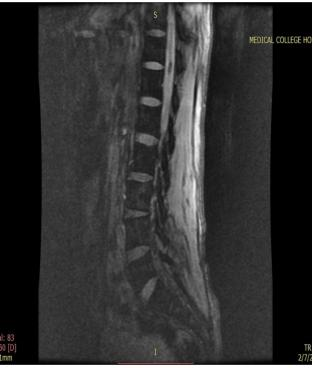

Fig 2: Sagittal MERGE sequence- showing foci of blooming within the cord – suggestive of haemmorhage

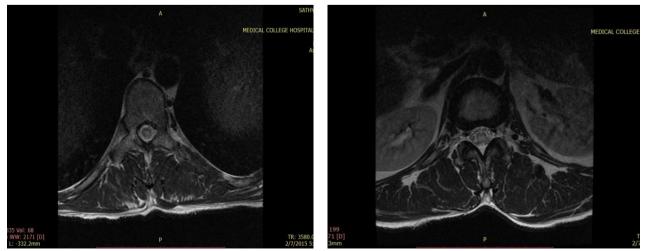

Fig 3 and 4: Axial sections showing T2 hyperintense signal involving cord

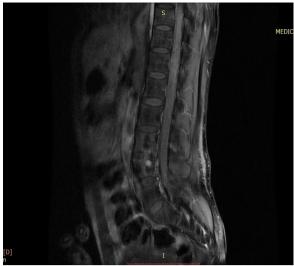

Fig 5: SAGITTAL T2 POST CONTRAST: heterogeneous post contrast enhancement involving dorsolumbar cord.

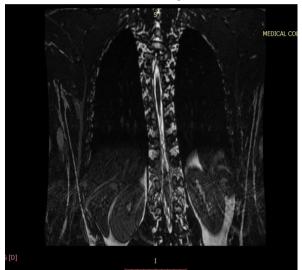

Fig 7: CORONAL FIESTA SEQUENCES- serpiginous flow voids involving dural space

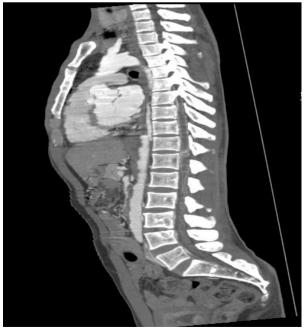

Fig 9: Sagittal section of contrast enhanced CT showing multiple tiny linear contrast enhanced vessels involving the dorsolumbar spinal cord. There is also a tangle of vessels noted within the cord at T11-T12 level. Arterial feeder appears to arise from the lumbar aorta and the draining vein being the hemiazygos vein.

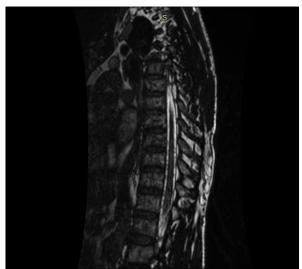

Fig 6: FIESTA SEQUENCE - multiple serpiginous flow voids involving dura of dorsolumbar cord.

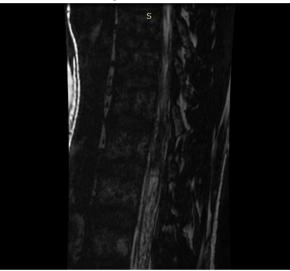

Fig 8: FIESTA sequence – showing multiple flow voids involving dural space which are serpiginous

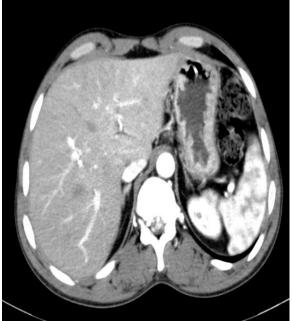

Fig 10: Axial contrast CT section showing abnormal intramedullary contrast enhancement within the thoracic spinal cord

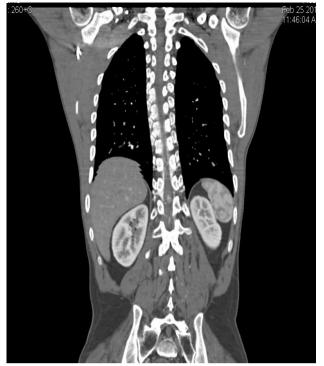

Fig 11: Coronal section of the contrast enhanced CT showing tiny serpiginous contrast enhancing vessels within the dorsolumbar spinal cord with a tangle of vessels appearing to form a nidus at T11-T12 level.

CONCLUSION

Spinal AV malformation should be considered in the differential diagnosis of a relapsing neurological symptom mimicking demyelinating illness. It may have a radiological resemblance to demyelination, but clinical neurological correlation and careful search for radiological evidence should be sought.

REFERENCES

1. Krings T, Geibprasert S; Spinal dural arterio venous fistulas. AJNR Am J of Neuroradiol 2009; 30: 639-48.

2. Anson JA, Spetzler RF. Classification of spinal arteriovenous malformations and implications for treatment. BNI quarterly 1992; 8:2-8.

3. Hassle W, Thorn A, Grote EH. Hemodynamics of spinal arteriovenous fistulas. J Neurosurg. 1989;70:360-370.

4. Koenig E, Thron A, Schrader V, Dichgans J. Spinal arteriovenous malformations and fistulae: clinical, neuroradiological and neurophysiological findings. J Neurol. 1989. 236: 260-266.

5. Parington MD, Rufenacht DA, Marsh WR, piepgras DG. Cranial and sacral dural arteriovenous fistulas as cause of myelopathy. J Neurosurg. 1992;76: 615-622.

6. Rosenblum B, Oldfield EH, Doppman JL, Di Chiro G. spinal arteriovenous malformations: a comparison of dural arteriovenous fistulas and intra dural ANMs in 81 patients. 1987; 67: 795-802.

7. Mironov A. pathogenetical consideration of spontaneous dural arteriovenous fistulas. Acta Neurochir. 1994; 131: 45-58.

8. Biondi A, Merland JJ, Hodes JE, pruvo JP, Reizine D. aneurysm of spinal arteries associated with intramedullary arteriovenous malformations. AJNR. 1992;13: 913-992.

9. Tacconi L, Lopez Izaquierdo BC, Symon L. Outcome and prognostic factors in the surgical treatment of spinal dural arteriovenous fistulas. Br J Neurosurg. 1997; 11: 298-305.

10. Harrison's text book of Internal Medicine. 18th edition:3373.

11. Barnwell SL, Halbach VV, Higashida RT, Hieshma G, Wilson CB. Complex dural arteriovenous fistulas. Results of combined endovascular and neurosurgical treatment in 16 patients. J Neurosurg. 1989: 71: 352-358.

12. Meisel HJ, Lasjaunias P, Brock M. Modern management of spinal and spinal cord vascular lesion. Minim invasive Neurosurg. 1995: 131: 45-58.

13. Nimi Y, Berenstein A, Setton A. Embolization of spinal dural arteriovenous fistulae: results and follow up. Neurosurgery. 1997: 40: 675-683.

14. Song JK, Vinuela F, Gobin P, Duckwiler GR, Murayama Y, Kureshi I, Frazee JG, Martin NA. Surgical and endovascular treatment of spinal dural arteriovenous fistulas: long-term disability assessment and prognostic factors. J Neurosurg(spine 2). 2001; 11: 298-305.

15. Westphal M, Koch C. Management of spinal dural arteriovenous fistulae using an interdisciplinary neuroradiological/neurosurgical approach: experience with 47 cases. Neurosurgery. 1999;45: 451-458.

Source of Support: Nil.

Conflict of Interest: None Declared.

Copyright: © the author(s) and publisher. IJMRP is an official publication of Ibn Sina Academy of Medieval Medicine & Sciences, registered in 2001 under Indian Trusts Act, 1882.

This is an open access article distributed under the terms of the Creative Commons Attribution Non-commercial License, which permits unrestricted non-commercial use, distribution, and reproduction in any medium, provided the original work is properly cited.

Cite this article as: V R Rajendran, K G Sajeeth Kumar, Sherinas.Rehiman, Arathi Narayanan, Mridul Kumar. Spinal Cord Arteriovenous Malformation: Presenting As Relapsing Paraplegia. Int J Med Res Prof. 2017; 3(4):164-67. DOI:10.21276/ijmrp.2017.3.4.034