

A Comparative Study on Rate of Healing of Venous Ulcers with or without Superficial Venous Surgery

Arun. S^{1*}, Rashmi Ravindran²

^{1*}Assistant Professor, Department of General Surgery, Government Medical College, Manjeri, Kerala, India. ²Assistant Professor, Department of Anaesthesiology, Government Medical College, Kozhikode, Kerala, India.

ABSTRACT

Introduction: Chronic venous ulceration leads to a high morbidity and financial burden to the individuals. Certain studies pointed out that superficial venous surgery should not be attempted when the venous ulcer is active.

Aim: To determine the ability of superficial venous surgery to heal active venous ulcers in lower limbs .

Material and Methods: Prospective study of 100 patients with active venous ulcers in lower limb with isolated superficial venous system incompetence were subdivided into a surgical group (a^1,b^1) and conservative group $(a^2 b^2)$ based on the maximum diameter 0.1-2 and 2.1 to 5 cms respectively. Patients in the surgical arm, underwent trendelenburg operation with multiple perforator surgery under local anaesthesia.

Results: The ulcers in subgroup (a^1) healed within one week, whereas those in $(a^2 \text{ took } 3 \text{ weeks for healing})$. The control group finding was 3 weeks and 5 weeks for (b^1) and (b^2) . Ulcers around the medial malleolus healed more rapidly than the ulcers around the lateral malleolus and dorsum. **Conclusion:** Superficial venous surgery in case of isolate venous reflux is able to promote ulcer healing faster than the conservative method with less complication rates. The healing rate was correlative with the ulcer size.

Key words: Ulcer, Varicose Veins, Veins, Venous Insufficiency.

*Correspondence to:

Dr. Arun. S,

Assistant Professor,

Department of General Surgery,

Government Medical College, Manjeri, Kerala, India.

Article History:

Received: 20-01-2017, Revised: 18-02-2017, Accepted: 01-03-2017

Access th	is article online
Website: www.ijmrp.com	Quick Response code
DOI: 10.21276/ijmrp.2017.3.2.030	

INTRODUCTION

Venous ulcers are chronic painless ones, typically situated on the medial side of the lower one third of the leg just above medial malleolus (gaiter area) with sloping edges, unhealthy granulation tissue in the floor and scanty discharge.1 It is superficial to the deep fascia, and has an indurated base. Surrounding skin is edematous, hyper pigmented and show evidence of dermatitis which is a sequlae of chronic venous insufficiency(CVI). Venous ulcers are shallow, but deep ulcers with punched out edges suggest arterial disease. Exposure of bone or tendon is a grave prognostic sign. History of previous deep vein thrombosis(DVT), thrombophilia, varicose veins are risk factors for ulceration. It arises due to increased hydrostatic pressure in the vein due to incompetency of the superficial veins or the perforators.² Chronic venous ulceration (CVU) is due to defective exchange of oxygen and metabolites following oedema, which is more prone for infection. Eighty percent of the CVU are medially placed whereas twenty percent of the ulcers are laterally placed and may be associated with reflux in the short saphenous system.³ Less than 5% is circumferential.

Venous ulcers above the gaiter area are rare, so a possibility of trauma, vasculitis or malignancy should be entertained, whereas atherosclerosis, neuropathy may be the cause for foot ulcers.⁴⁻⁶ Women are more affected than men with a presentation around 40-60 years. Certain studies pointed out that superficial venous surgery should not be attempted when the venous ulcer is active. We tried to assess whether superficial venous surgery in the presence of active venous ulceration will be beneficial in ulcer healing.

AIM

To determine the ability of superficial venous surgery to heal active venous ulcers in lower limbs with isolated superficial venous incompetence.

MATERIAL AND METHODS

Prospective study of patients with venous insufficiency and ulceration presenting to general surgery department at a tertiary care hospital in north Malabar from 2006 to 2015. A random selection of 100 patients into each group (cases and

controls 50 each) with solitary venous ulcers in lower limb of size not exceeding 5cm where chosen.

Inclusion criteria

Patients with active venous ulcers in lower limb with isolated superficial venous system incompetence diagnosed clinically and by venous Doppler were included.

Exclusion criteria

Patients with peripheral vascular diseases, malignant ulcers, secondary varicosities, deep venous thrombosis, multiple ulcers, asculitis, neuropathy and post sclerotherapy were excluded.

The ulcers were predominantly around the medial malleolus

and was subdivided into a surgical group (a^1,b^1) and conservative group $(a^2 b^2)$ based on the maximum diameter 0.1-2cm and 2.1 to 5cm. The subgroups $(a^1 \text{ and } a^2)$ were 40 and subgroup $(b^1 \text{ and } b^2)$ were 10. Both groups after clinical and sonological evaluation are admitted in the wards for one week. The ulcers were reassessed in the 2^{nd} , 4 th, 6 th postop days respectively and also after 2,4, and 6 weeks in both arms . The ulcers were cleaned with saline and dressings were given with sterile gamgy pads. No topical applications were used. Compression hosiery was advised and foot end of the bed was elevated. The ulcer size was measured using the impression size on a gamgy pad.

Table 1: Comparison between the surgical arm and conservative arm

100 venous ulcers				
Surgical treatment(50 cases)		Conservative (50)		
0-2 cm	2.1-5cm	0-2 cm	2.1-5cm	
40 cases	10 cases	40	10	
Heals by	Heals by	Heals by	Heals	
1 week	3 weeks	3 weeks	5 weeks	

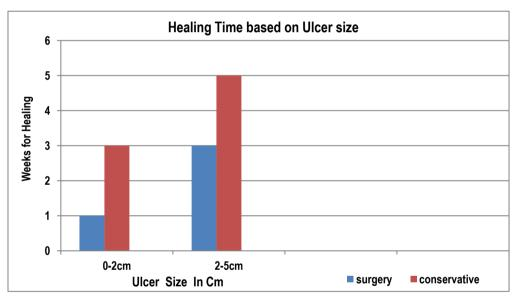

RESULTS

Patients in the surgical arm (A), underwent trendelenburg operation with multiple perforator surgery under local anaesthesia. The ulcers in subgroup (a) of size 0.1 -2 cm after surgery healed within one week, whereas those in subgroup (b) 2.1-5 cm took on an average 3 weeks for healing. The control group finding was 3 weeks and 5 weeks for 0.1-2 cm and 2-5 cms the sized ulcers Table 1. After surgery ulcers around the medial malleolus healed more rapidly than the ulcers around the lateral malleolus and dorsum. The wound infection rate was 25 and prolonged hospital stay for more than one week was for 5 cases in the surgical arm (10%). There were no recurrences within the follow up period of 1 year. Applying MANN-WHITNEY U test for sub group (a) ulcers less than 2 cms size, the mean healing time was 1.68 weeks in the surgical group, whereas for those managed conservatively, the mean healing time was 3.9 weeks. The subgroup (b) ulcers the mean healing time in surgical group was 3.4 weeks whereas for the conservative group was 6.3 weeks.

DISCUSSION

Carl Arnold Ruge is credited with having first defined varicose vein as "any elongated and tortuous vein irrespective of the size." Various classifications were proposed by people like Widmer, Sytchev, Porter.7-9 More recent and comprehensive CEAP classification was devised by the American venous forum meeting in 1994 and is based on four elements like clinical presentation, etiology, anatomical areas affected, pathophysiology found.¹⁰ It is generally accepted that CVI and CVU are due to sustained ambulatory venous hypertension.¹¹ However the individual susceptibility to venous hypertension appears to be quite variable. Browse and Bernand suggested that the fibrin cuffs they had observed on histological sections around dermal capillaries affected by CVI were acting as barriers to oxygen diffusion and leading to local tissue ischemia.12 These cuffs develop because of disturbed starlings forces that lead to deposition of protein and because of reduced fibrinolytic activity observed in both endothelium and vein wall of patients with CVI. Fibrin cuff contain laminin, fibronectin, tenascin, and type

IV collagen. Coleridge - Smith proposed that the leucocytes were blocking the capillaries of the skin and causing skin damage by interrupting nutritive flow as well as by becoming activated and releasing harmful moieties.13 In patients with CVI, the creation of acute venous hypertension in the leg by motionless dependency leads to neutrophill activation as shown by the release of neutrophil eastase and lactoferrin as well as changes in the expression of the neutrophil activation marker CD11b. Endothelial cell activation and injury as shown by the release of soluble adhesion molecules involved in leucocyte binding and Von willebrand factor. All these factors lead to chronic venous ulcers or ulcers that fail to heal, which can be seen as a model of the failing wound. These ulcers during olden times were managed conservatively by bandaging, limb elevation and execises.14 Recently trend has shifted to surgeries in superficial venous system with active ulcers.¹⁵ Adam D et al studied a group of 49 (24 men, 25 women, between 27-90 years). Fourteen limbs had varicose veins (CEAP 2-4) and 39 had active CVU, (CEAP 6). Ulcer healing occurred in 30 out of 39 limbs in 12 months with a median healing time of 61 days (77%). They concluded that there is a definite role for superficial venous surgery in the management of patients with complicated disease. A systematic review by Howard et al suggested that superficial venous surgery is associated with similar rates of ulcer healing to compression alone, but with less recurrence.¹⁶ The effects of postoperative compression and DVI on the efficacy of surgery are still unclear. The ESCHAR trial establishes a 1A recommendation that ligation and stripping of the GSV is associated with the prevention of ulcer recurrence. At present, there is no compelling level 1 evidence to provide a grade A recommendation that the treatment of ICPVs alone affects venous ulcer healing or recurrence.17 Rolandas etal treated 130 patients where he achieved a healing rate of 95.8% for ulcers < 3cm, 79% and 37.7% for ulcers 3-6 and > 6 cm respectively. Healing was complete in 135 ulcers (94.4%) at the end of one year[18]. Clinical practice guidelines of the Society for Vascular Surgery and the American Venous Forum recommend compression therapy as the primary treatment to aid healing of venous ulceration.18

In our study, the ulcers of size 0.1 -2 cm after surgery healed within one week, whereas those of 2.1-5 cm took on an average 3 weeks for healing. Those ulcers managed by conservative treatment the mean healing time was 3.4 and 6.3 weeks respectively in their corresponding sizes. It definitely leads to earlier healing of the active ulcers.

CONCLUSIONS

Superficial venous surgery in case of isolate venous reflux is able to promote ulcer healing faster than the conservative method with less complication rates. The healing rate was correlative with the ulcer size.

REFERENCES

1. Collins L, Seraj S. Diagnosis and treatment of venous ulcers. American family physician. 2010 Apr 15;81(8):989.

2. Neglen P. Prevention and treatment of venous ulcers in primary chronic venous insufficiency. Journal of vascular surgery. 2010 Nov 30; 52(5):15S-20S.

3. Agale SV. Chronic leg ulcers: epidemiology, aetiopathogenesis, and management. Ulcers. 2013 Apr 22.

4. Meyer V, Kerk N, Meyer S, Goerge T. Differential diagnosis and therapy of leg ulcers. JDDG: Journal der Deutschen Dermatologischen Gesellschaft. 2011 Dec 1;9(12):1035-52.

5. Pannier F, Rabe E. Differential diagnosis of leg ulcers. Phlebology. 2013 Mar 1;28(suppl 1):55-60.

6. Kirsner RS, Vivas AC. Lower-extremity ulcers: diagnosis and management. British Journal of Dermatology. 2015;173(2):379-90.

7. Biland L, Widmer LK. Varicose veins (VV) and chronic venous insufficiency (CVI). Medical and socio-economic aspects, Basle study. Acta Chirurgica Scandinavica. Supplementum. 1988;544:9.

8. Bergan JJ. How Should Venous Disease Be Classified ?. InVenous Disease 1999 (pp. 73-79). Springer London.

9. Porter JM, Moneta GL, on Chronic AI, Disease V. Reporting standards in venous disease: an update. Journal of Vascular Surgery. 1995 Apr 30;21(4):635-45.

10. Kistner RL, Eklof B, Masuda EM. Diagnosis of chronic venous disease of the lower extremities: the "CEAP" classification. InMayo Clinic Proceedings 1996 Apr 30 (71(4), pp. 338-345). Elsevier.

11. Partsch H. Compression therapy: clinical and experimental evidence. Annals of vascular diseases. 2012;5(4):416-22.

12. Liu YC, Margolis DJ, Isseroff RR. Does inflammation have a role in the pathogenesis of venous ulcers?: a critical review of the evidence. Journal of Investigative Dermatology. 2011 Apr 30;131(4):818-27.

13. Verma H, Tripathi RK. Venous Ulcer. In Ulcers of the Lower Extremity 2016 (pp. 141-162). Springer India.

14. Nair B. Compression therapy for venous leg ulcers. Indian dermatology online journal. 2014 Jul 1;5(3):378.

15. Van Gent WB, Catarinella FS, Lam YL, Nieman FH, Toonder IM, van der Ham AC, Wittens CH. Conservative versus surgical treatment of venous leg ulcers: 10-year follow up of a randomized, multicenter trial. Phlebology. 2015 Mar;30(1_suppl):35-41.

16. Howard DP, Howard A, Kothari A, Wales L, Guest M, Davies AH. The role of superficial venous surgery in the management of venous ulcers: a systematic review. European Journal of Vascular and Endovascular Surgery. 2008 Oct 31;36(4):458-65.

17. O'Donnell TF. The present status of surgery of the superficial venous system in the management of venous ulcer and the evidence for the role of perforator interruption. Journal of vascular surgery. 2008 Oct 31;48(4):1044-52.

18. Gloviczki P, Comerota AJ, Dalsing MC, Eklof BG, Gillespie DL, Gloviczki ML, Lohr JM, McLafferty RB, Meissner MH, Murad MH, Padberg FT. The care of patients with varicose veins and associated chronic venous diseases: clinical practice guidelines of the Society for Vascular Surgery and the American Venous Forum. Journal of vascular surgery. 2011 May 31;53(5):2S.

Source of Support: Nil. Conflict of Interest: None Declared.

Copyright: © the author(s) and publisher. IJMRP is an official publication of Ibn Sina Academy of Medieval Medicine & Sciences, registered in 2001 under Indian Trusts Act, 1882. This is an open access article distributed under the terms of the Creative Commons Attribution Non-commercial License, which permits unrestricted non-commercial use, distribution, and reproduction in any medium, provided the original work is properly cited.

Cite this article as: Arun. S, Rashmi Ravindran. A Comparative Study on Rate of Healing of Venous Ulcers with or without Superficial Venous Surgery. Int J Med Res Prof. 2017; 3(2):149-51. DOI: 10.21276/ijmrp.2017.3.2.030